

Position-Related Recurrent Disc Herniation



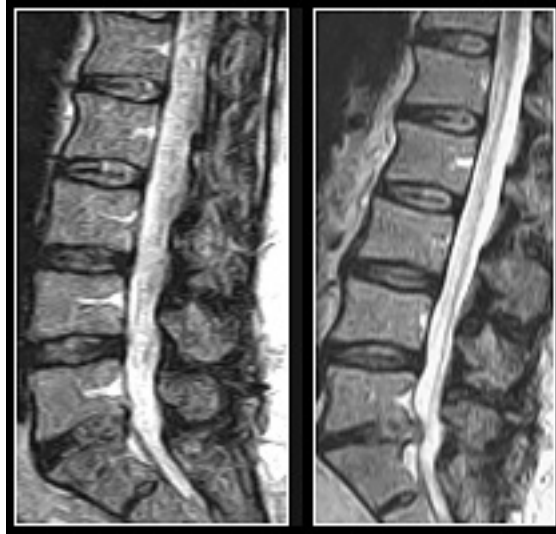

Images courtesy of Manuel S. Rose, M.D.
Rose Radiology Centers

Clinical Case Overview

The recumbent scan for this patient with right-sided radiculopathy following partial discectomy is shown on the left. The upright scan (right) shows a disc herniation at L5/S1.