

Ligamentous Rupture Associated With Mobile Anterolisthesis



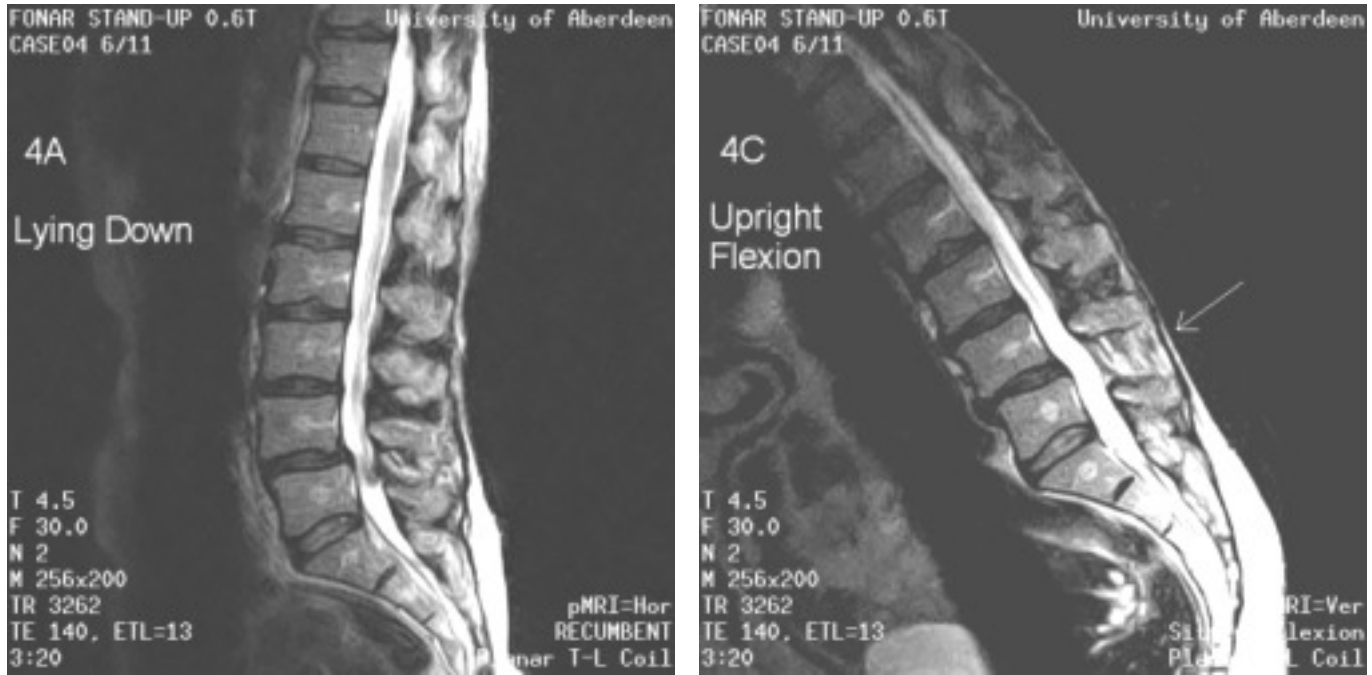

Images courtesy of University of Aberdeen

Clinical Case Overview

Anterolisthesis at L4/5 is noted in the recumbent view (4A). The standing flexion scan (4C) shows an interspinous ligamentous rupture at the L4/5 level (arrow).